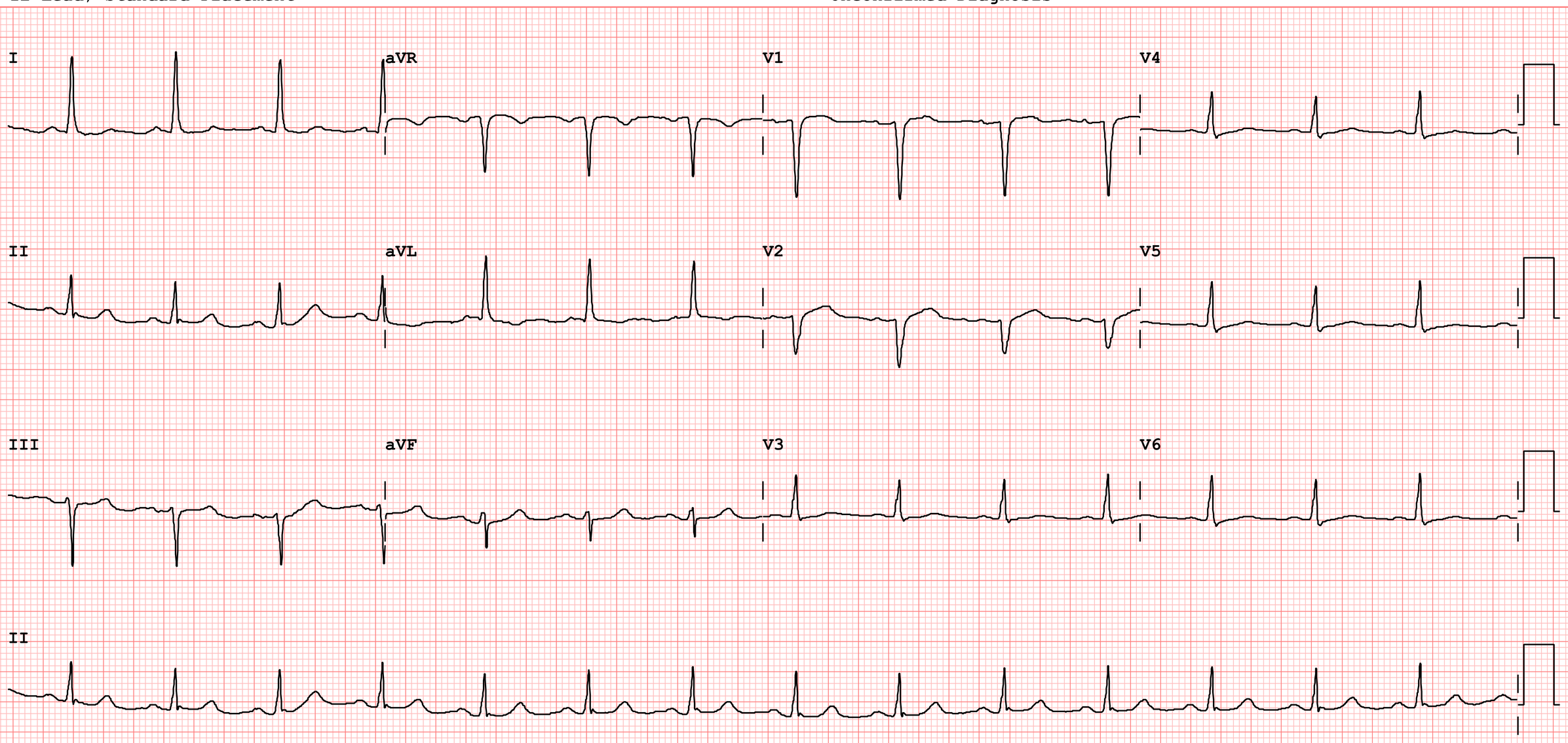
PONUGOTI ARAVINDARAO 11/12/2021 18:31:53

61 Years Male SRINIVASA HEART CENTRE,HNK,WGL.

Rate	87	. SINUS RHYTHM	normal P axis, V-rate 50- 99
RR	690	. PROBABLE ANTEROSEPTAL INFARCT, OLD	Q >30mS & abn ST-T, V1-V2
PR	148		
QRSD	94		
QT	354		
QTcB	426		
QTcF	401		
--AXIS--			
P	29		
QRS	2		
T	70		

- ABNORMAL ECG -

12 Lead; Standard Placement Unconfirmed Diagnosis



Device: Speed: 25 mm/sec Limb: 10 mm/mV Chest: 10.0 mm/mV F 60~ 0.15-150 Hz 100B CL P?